

## Medical Report

**Date** : 11-02-2025  
**File No.** : 300174602  
**Name** : Abdullah Jaber Hammad Alsaidy  
**National Id** : 1068162567  
**Gender** : Male  
**Age** : 39 Year 2 Months 3 Days  
**Nationality** : Saudi

### VITAL SIGNS:

( [Weight: 73 Kg], [Height: 160 Cm], [BMI: 28.5 Kg/Cm<sup>2</sup>], [BP: 129/81 mmHg], [Temp: 37.1 C], [Pulse: 102 Bp/m], [Respiration: 20 Min(s)], [SPO<sub>2</sub>: 99%], [Pain Scale: No Pain] )

### DURATION OF ILLNESS:

1 Day

### CHIEF COMPLAINT:

blurred vision both eyes since childhood

known retinitis pigmentosa

### SIGNIFICANT SIGNS:

Visual acuity

Rt eye Counting finger 1/2 metre

Lt eye Counting finger 1/2 metre

GS OD -3.5 -1@15 OS -4.5 -3@170

Clear cornea

cortical cataract both eyes

Normal pupil reactions

Intraocular pressure 16 18

Fundus: pale optic disc both eyes,

Dull foveal reflex suspected macular edema,  
bone specule pigmentosa both eyes

## Medical Report

<b>Date</b>	: 11-02-2025	<b>Gender</b>	: Male
<b>File No.</b>	: 300174602	<b>Age</b>	: 39 Year 2 Months 3 Days
<b>Name</b>	: Abdullah Jaber Hammad Alsaidy	<b>Nationality</b>	: Saudi
<b>National Id</b>	: 1068162567		

For dilated fundus exam  
For OCT macula and fundus photo to rule out diabetic retinopathy and confirm the diagnosis

oct macula and fundus photo done  
severe chorioretinal scar in macula both eyes  
patient ask for any hope of vision  
refer to higher center for retina and genetic consultation

### PRINCIPLE DIAGNOSIS:

---

H35.9: Retinal disorder, unspecified

### OTHER DIAGNOSIS:

---

H30.9: Chorioretinal inflammation, unspecified

### ALLERGIES:

---

NKA, No Known Allergies

### OTHER SERVICES:

---

FUNDUS EXAM  
SCREENING COLOR FUNDUS PHOTOGRAPH  
OPTICAL COHERENCE TOMOGRAPHY(OCT)  
REFRACTION-1

## Medical Report

<b>Date</b>	: 11-02-2025	<b>Gender</b>	: Male
<b>File No.</b>	: 300174602	<b>Age</b>	: 39 Year 2 Months 3 Days
<b>Name</b>	: Abdullah Jaber Hammad Alsaidy	<b>Nationality</b>	: Saudi
<b>National Id</b>	: 1068162567		



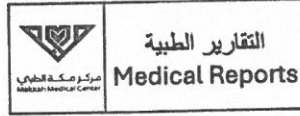

This report has been signed Electronically

**Dr. Elatta Kamal Hassan**  
Consultant Ophthalmologist

This report has been signed Electronically

**Entry User**  
**Elatta Kamal Osman Has**

**Medical Director**